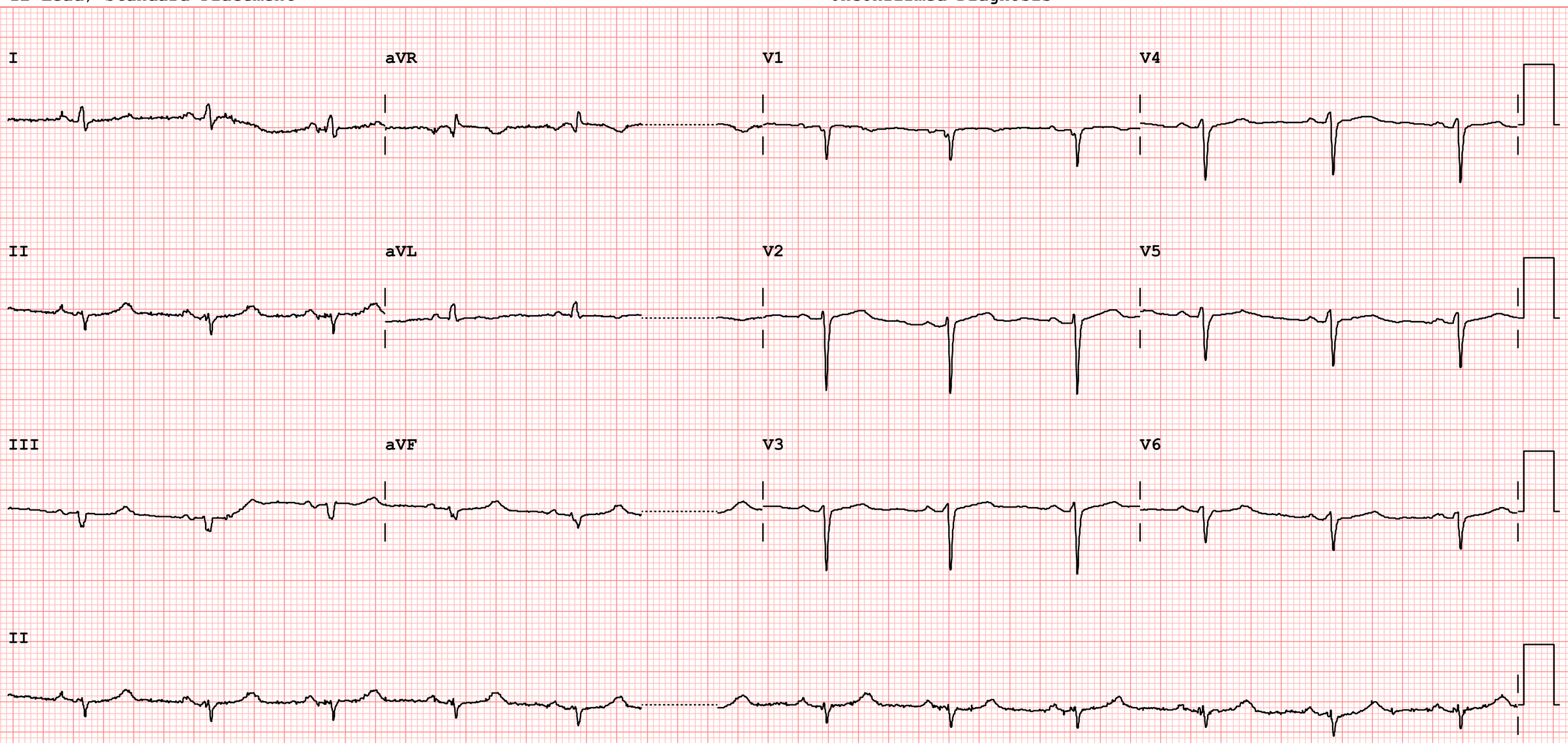
KHUSHALCHANDGOSAR 02/07/2024 18:47:27

66 Years Male SRINIVASA HEART CENTRE,HNK,WGL.

Rate	72	. SINUS RHYTHM	normal P axis, V-rate 50- 99
RR	833	. VENTRICULAR PREMATURE COMPLEX	V complex w/ short R-R interval
PR	139	. INFERIOR INFARCT, OLD	Q >35mS, II III aVF
QRSD	99	. CONSIDER ANTERIOR INFARCT	Q >30mS in V2-V5
QT	397		
QTcB	435		
QTcF	422		
--AXIS--			
P	29		
QRS	-60		
T	73		

- ABNORMAL ECG -

12 Lead; Standard Placement Unconfirmed Diagnosis



Device: Speed: 25 mm/sec Limb: 10 mm/mV Chest: 10.0 mm/mV F 60~ 0.15-150 Hz 100B CL P?